## Acute cardiopulmonary failure after a CT scan

Dimitris Mpompotas, Paulina Stogiou, Vassiliki Dramba, Anna Michopoulou, Aikaterini Mitka, Antonis Antoniadis

Department of Pneumonology, General Hospital Serres, Greece A 69-year-old male patient presented with retrosternal pain, acute dyspnea, tachypnea, cyanosis, tachycardia, hypotension and acute hypoxemic respiratory failure during a chest and abdomen CT scan. The chest X-ray was indicative of pulmonary edema (Figure 1). The initial differential diagnosis included the presence of allergic shock or acute pulmonary edema. In a more thorough evaluation of the chest CT scan (Figure 2) the attending physicians observed the presence of air in the azygos vein (Figure 2). A plausible diagnosis of air embolism during the process of the CT scan was made and the patient was set in a left lateral decubitus position and was treated with high concentration of oxygen and diuretics. The patient's clinical presentation and arterial blood gases presented a prompt improvement, with a subsequent amelioration of the chest CT scan findings (Figure 3).

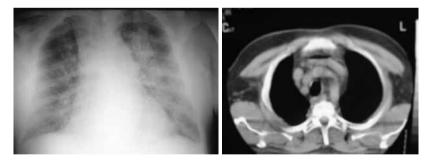

FIGURE 1

**FIGURE 2** 

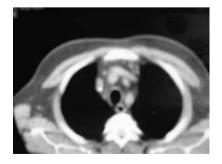

**FIGURE 3** 

## Correspondence to:

Dr Antoniadis Antonis Director Department of Pneumonology Serres General Hospital, Greece email: antonis100@gmail.com